DEPARTMENT OF CARDIAC SCIENCES

DISCHARGE SUMMARY

CARDIOLOGIST	CARDIAC ANESTHESIA
Dr. Nishant Tripathy	Dr. Dhiraj Ambastha
Dr. Prof. Ashok Kumar	

PATIENT NAME	Mrs Kamla Devi	AGE/SEX	60 Years /Female
UHID NO:	HAH2026006670	IPD NO:	EMR2026001040
D.O.A	14.10.2026	D.O.D	16.10.2026
Address:	Baliey road patna bihar Patna , Bihar , India		

PRIMARY PHYSICIAN: Dr. Prof. Ashok Kumar

FINAL DIAGNOSIS:

- K/C/O – HTN, DM II
- DCMP with Severe LV dysfunction, LVEF – 30%
- P/ CAG – Normal coronaries (16.10.2026)

ADMITTING COMPLAINTS:

- Chest pain on & off
- Constipation

HOSPITAL COURSE:

A 60-year-old female patient presented to the Emergency Department with complaints of intermittent chest pain. Initial treatment was provided, following which the patient was shifted to the CCU. All relevant investigations were carried out. In view of abdominal discomfort, a gastroenterology consultation was sought, and the advice was followed. The patient was evaluated and advised to undergo CAG. After discussion with the family members and obtaining informed consent, the patient was shifted to the Cath Lab, and CAG was performed on 16.10.2026, which revealed **normal coronaries**. In view of the same, **medical follow-up** was advised. The patient was shifted to the CCU for observation and monitoring. She remained hemodynamically stable and afebrile and is being discharged with the following advice.

DISCUSSION: Case was discussed with the patient and relatives. All the risk and benefits were discussed with the patient & attendants.

EXAMINATIONS (on discharge):

BP: 120/80mmHg
HR: 64/bpm Chest: B/L AE (+)
SPO2: 99% CVS: S1S2 (+)

INVESTIGATIONS:

ECHO: - DCMP
Global LV hypokinesia
Dilated LV
Severe MR
Mild TR (PASP – 40 mmHg), Mild PAH
Moderate LV dysfunction, LVEF – 40%
Grade II LVDD
No PE /Clot

Scanned with OKEN Scanner

PROCEDURE DONE:

- CAG done on 16.10.2026 which revealed **normal coronaries (**Detail attached).

ADVICE ON DISCHARGE:

Sl.	Medicine Name	Dose	Timing- Freq.	Duration
1	TAB. ROSEDAY 10mg	0 – 0 - 1	1 tab once daily at night	
2	TAB. CARDIVAS 3.125mg	1 – 0 - 1	1 tab twice daily	
3	TAB. DYTOR E 10 FDC	1 – 0 – 0	1 tab once daily	
4	TAB. SACUVAL 50mg	1 – 0 - 1	1 tab twice daily	
5	TAB. OXRA 10mg	1 – 0 – 0	1 tab once daily	
6	TAB. FLAVEDON OD 80mg	1 – 0 – 0	1 tab once daily	
7	TAB. COBADEX CZS	1 – 0 – 0	1 tab once daily	
8	TAB. NUCLONA PLUS LS	0 – 0 - 1	1 tab once daily at night	
9	CAP. GANATONE ~~TOTAL~~ 50	1 – 0 – 0	1 tab once daily before BF	
10	SYP. DUPHALAC – 30ml	SOS	SOS at night	

PLAN: - Medical follow up.
Note: - Review in CARDIAC OPD after 5 days with CBC, KFT & Blood Sugar (F) report.
Kindly bring all reports and medicines when you come to see your doctor.
Kindly report back to your referring physician for further follow-up
All drugs to continue till next review
DIET – AS ADVISED
SPECIAL INSTRUCTION:
Drugs especially ECOSPRIN / CLOPIDOGREL/ PRASUGREL/ TICAGRELOR are lifesaving drugs in case of angioplasty Please do not stop them without cardiologist advice.
All drugs may have some side effects discuss with your doctor before going home and report any unusual finding immediately. Do not stop or alter any drug without Doctor's advice.
In emergency (Chest pain, Breathlessness, Palpitation, Syncope, etc) Report immediately to nearest Doctor/Hospital.
For next appointment or any query call to 8544015151.

Dr. Nishant Tripathy
MD (Medicine), DM (Cardiology)
FESC, FSCAI
(HOD – Department Of Cardiac Science)

Dr. Prof. Ashok Kumar
MD (Medicine), DM (Cardiology)
FACC, AFESC, FSCAI
Director Cardiology

DR. Dhiraj Kumar Ambastha
MBBS, DA, IDCC
Head of Critical Care

Patient /Patient Representative

Typed By: **RISHIKESH**

Scanned with OKEN Scanner

HDNA AAROGYAM HOSPITAL
CARE | COMPASSION | CURE

PATIENT SAFETY & QUALITY OF CARE
NABH
PRE ACCREDITED

CORONARY ANGIOGRAPHY REPORT – (16.10.2026)

PATIENT NAME	Mrs Kamla Devi	AGE/SEX	60 Years /Female
UHID NO:	HAH2026006670	IPD NO:	EMR2026001040
PROCEDURE DONE BY: Dr. Prof. Ashok Kumar			

Diagnosis:

- K/C/O – HTN, DM II
- DCMP with Severe LV dysfunction, LVEF – 30%

Approach: Right Radial Access.
Catheter Used: 5F Tiger catheter.
Contrast Used: Omnipaque.

CORONARY ANGIOGRAPHY

- **LM** : Normal
- **LAD** : Normal.
- **D1** : Normal
- **LCX** : Normal.
- **OM** : Normal.
- **RCA(D)** :Normal

Complications: Nil

IMPRESSION: - Normal.

PLAN: - Medical Follow up

Dr. Nishant Tripathy
MD (Medicine), DM (Cardiology)
FESC, FSCAI
(HOD – Department Of Cardiac Science)

Dr. Prof. Ashok Kumar
MD (Medicine), DM (Cardiology)
FACC, AFESC, FSCAI
Director Cardiology

DR. Dhiraj Kumar Ambastha
MBBS, DA, IDCC
Head of Critical Care

Patient /Patient Representative

Typed By: **RISHIKESH**

Scanned with OKEN Scanner

— / — mmHg

60 Years Female

2PM
16/10/26

QRS	82 ms
QT / QTcBaz	436 / 457 ms
PR	144 ms
P	98 ms
RR / PP	906 / 909 ms
P / QRS / T	43 / -9 / -75 degrees

Normal sinus rhythm
Possible Left atrial enlargement
Left ventricular hypertrophy
ST & T wave abnormality, consider anterolateral ischemia
Abnormal ECG

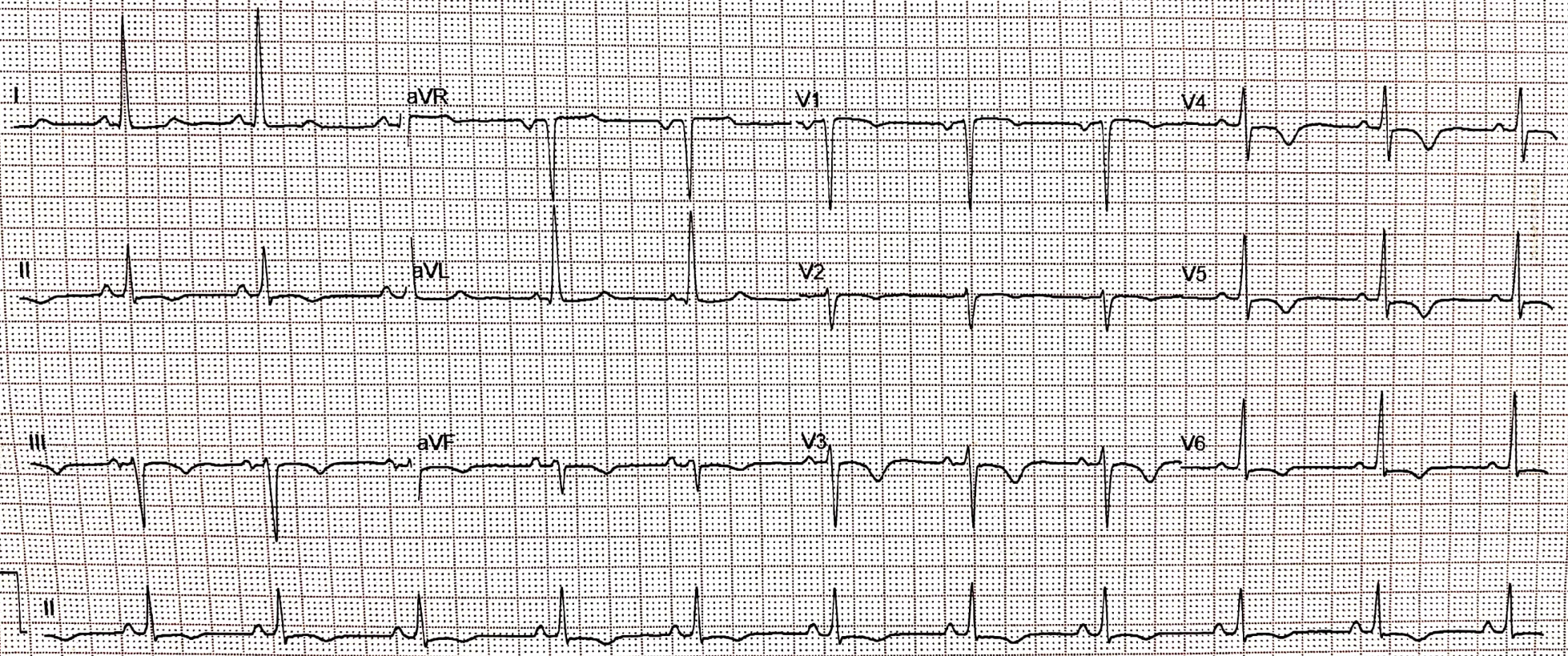

10-10-2026, 12:30 pm

Unconfirmed

GE MAC2000 1.1 12SL™ v241 25 mm/s 10 mm/mV ADS 0.56-20 Hz 50 Hz 4x2.5x3_25_R1 1/1

[redacted]

Scanned with OKEN Scanner

HDNA Aarogyam Hospital
(A Unit Of Curemark Healthcare Pvt. Ltd.)

IAS Colony, U Turn Off Rupaspur Flyover, Behind Alankar Maruti Showroom, Off Bailey Road, Rupaspur, Patna, Bihar -801503
CONTACT : 8544015151, 8544025151 Email:info@aarogyamhdna.com
GSTIN No.:10AAKCC3745K1ZQ

UHID No.	: HAH2026006670	Request No.	: 44087
Patient Name	: Mrs Kamla Devi	Collection Date & Time	: 16/10/2026 12:49:42
Age/Sex	: 60 Y/F	Receiving Date & Time	: 16/10/2026 12:50:27
Phone/Mob No.	: 9431062787	Reporting Date & Time	: 16/10/2026 12:53:40
Doctor Name	: Dr Prof Ashok Kumar	Billing Category	: Cash
Patient Type	: IPD	Report Stage	: Provisional
Ward/Bed No.	: Twin Sharing / A		

BIOCHEMISTRY

Test Name	Result	Unit	Normal Range
ELECTROLYTES SERUM			
SODIUM	142.0	mEq/L	135-145
POTASSIUM	4.7	mEq/L	3.5-5.5
CHLORIDE	**106.0**	mEq/L	95-105

* * * * * *

Technician	Printed By	Printed Date & Time
Jitendra	Jitendra	16/10/2026 12:53:46

1

IMPORTANT INSTRUCTION

The investigation results should be interpreted in conjunction with the clinical findings by the referring physician.
Results may vary between laboratories.
These test results are not valid for medico-legal purposes.

Scanned with OKEN Scanner

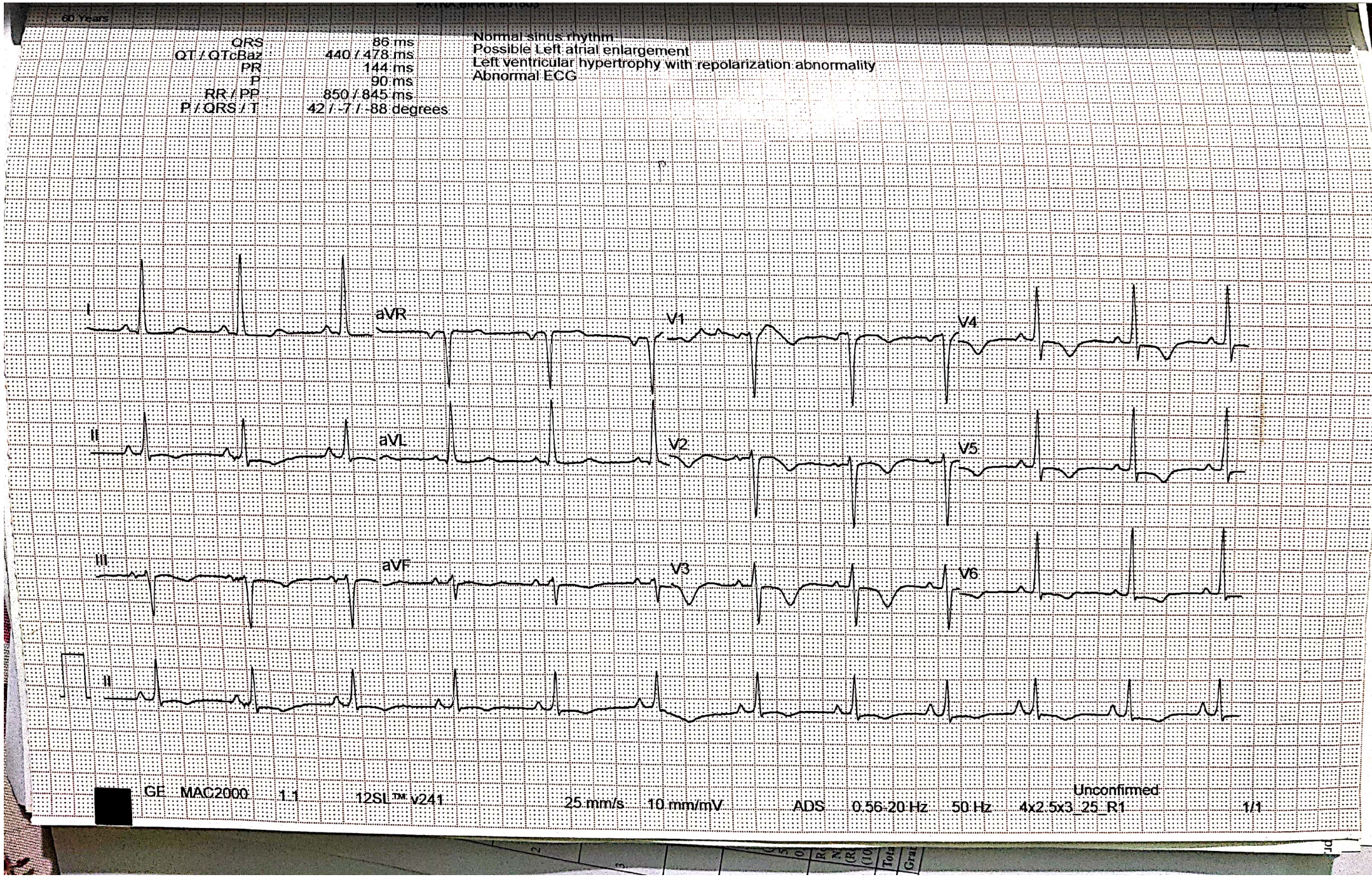

Scanned with OKEN Scanner

OPD Dispatch

HDNA AAROGYAM HOSPITAL
CARE | COMPASSION | CURE

PATIENT SAFETY & QUALITY OF CARE — NABH — PRE ACCREDITED

UHID No.	: HAH2026006670	Request No.	: 44025
Patient Name	: Mrs Kamla Devi	Collection Date & Time	: 15/10/2026 06:56:32
Age/Sex	: 60 Y/F	Receiving Date & Time	: 15/10/2026 06:57:05
Phone/Mob No.	: 9431062787	Reporting Date & Time	: 15/10/2026 08:58:06
Doctor Name	: Dr Prof Ashok Kumar	Billing Category	: Cash
Patient Type	: IPD	Report Stage	: Final
Ward/Bed No.	: Twin Sharing / A		

HEMATOLOGY

Test Name	Result	Unit	Normal Range
HEMOGLOBIN	11.1	g/dl	12-17
TLC And DLC	8180	/cumm	4000-11000
TLC			
DIFFERENTIAL COUNT (DLC)			
Neutrophils	63	%	40-75
Lymphocyte	31	%	20-40
Eosinophil	02	%	0-6
Monocytes	04	%	2-10
Basophil	00	%	0-1

Dr Ravi Prabhat
MBBS, MD
Consultant Pathologist
Reg. No-BCMR-52497

* * * * * *

Technician	Printed By	Printed Date & Time
Ujjval	Kamit	15/10/2026 23:47:41

IMPORTANT INSTRUCTION

1. The investigation results should be interpreted in conjunction with the clinical findings by the referring physician.
2. Results may vary between laboratories.
3. These test results are not valid for medico-legal purposes.

Scanned with OKEN Scanner

OPD Dispatch

HDNA AAROGYAM HOSPITAL
CARE | COMPASSION | CURE

PATIENT SAFETY & QUALITY OF CARE
NABH
PRE ACCREDITED

UHID No.	: HAH2026006670	Request No.	: 44025
Patient Name	: Mrs Kamla Devi	Collection Date & Time	: 15/10/2026 06:56:30
Age/Sex	: 60 Y/F	Receiving Date & Time	: 15/10/2026 06:57:02
Phone/Mob No.	: 9431062787	Reporting Date & Time	: 15/10/2026 08:57:37
Doctor Name	: Dr Prof Ashok Kumar	Billing Category	: Cash
Patient Type	: IPD	Report Stage	: Final
Ward/Bed No.	: Twin Sharing / A		

BIOCHEMISTRY

Test Name	Result	Unit	Normal Range
ELECTROLYTES SERUM			
SODIUM	138.0	mEq/L	135-145
POTASSIUM	3.3	mEq/L	3.5-5.5
CHLORIDE	97.0	mEq/L	95-105
CALCIUM SERUM	10.05	mg/dl	8.5-10.5

Dr Ravi Prabhat
MBBS, MD
Consultant Pathologist
Reg. No-BCMR-52497

* * * * * *

Technician	Printed By	Printed Date & Time
Ujjval	Kamit	15/10/2026 23:47:45

IMPORTANT INSTRUCTION
1. The investigation results should be interpreted in conjunction with the clinical findings by the referring physician.
2. Results may vary between laboratories.
3. These test results are not valid for medico-legal purposes.

Scanned with OKEN Scanner

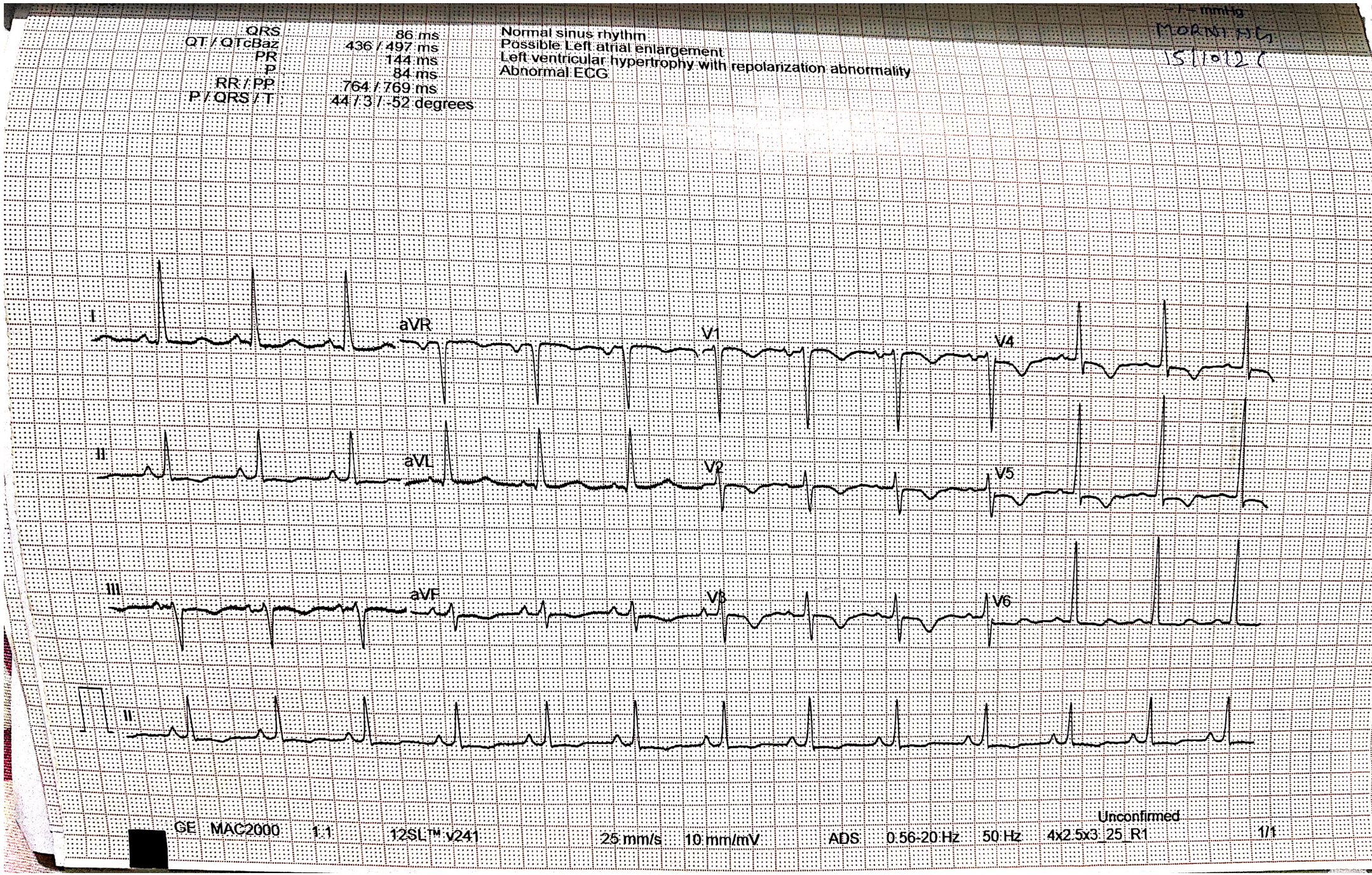

Scanned with OKEN Scanner

HDNA AAROGYAM HOSPITAL
CARE | COMPASSION | CURE

PATIENT SAFETY & QUALITY OF CARE
NABH
PRE ACCREDITED

USG OF WHOLE ABDOMEN

PATIENT NAME	Mrs. Kamla Devi	AGE/SEX	60 year/ Female
UHID NO:	HAH2026006670	DATE	14.10.2026

Findings:

Liver: is normal in size (13.2 cm).Normal echogenicity. No focal lesion seen. No intrahepatic biliary dilation seen. Hepatic veins & portal vein radicals are normal.

Gall Bladder: GB is normal in distension. No evidence of calculus. Wall thick is normal. CBD is normal in course & calibre.

Pancreas: Shows normal in size and Parenchymal echotexture.

Spleen: is normal in size (9.8 cm). No focal lesion seen.

Both Kidneys: are normal in size and echotexture. CMD is maintained. No hydronephrosis seen. No calculus seen.

Right Kidney: 9.2 cm

Left Kidney: 9.5 cm

Urinary Bladder: Normal in distension. Wall thickness is normal. Lumen is clear.

Uterus: is atrophic. Both Adnexa are normal.

No ascites seen

B/L minimal pleural effusion seen

Impression:

- **Bilateral minimal pleural effusion.**
- **Rest of the scan is normal.**

Consultant Radiologist

Scanned with OKEN Scanner

HDNA
AAROGYAM
HOSPITAL
CARE | COMPASSION | CURE

PATIENT SAFETY & QUALITY OF CARE
NABH
PRE ACCREDITED

Report of Echocardiography/Colour Doppler studies IPD

Patients Name : Kamla Devi	Report Date :14.10.2026
Age/Sex : 60yrs /F	Ref. By : Dr. Ashok Kumar

Bedside 2D Echo:

- Jerky septum
- Global LV Hypokinesia
- Dilated LA and LV
- Moderate MR
- Mild TR(PASP-50mmHg),Moderate PAH
- Severe LV systolic dysfunction with ejection fraction LVEF=30%
- Grade II LVDD
- IVC is high in size(1.9cm)< 50% respiratory collapse
- No Pericardial Effusion/Clot

Dr. Nishant Tripathy
MD, DM (Cardiology)
FESC, FSCAI
(HOD - Dept of cardiac sciences)

Dr. Ashok Kumar
MD,DM (Cardiology)
AFESC,FSCAI
(Director - Dept of cardiac sciences)

Dr. K K Keshri
MBBS, MD
(Fellowship in Clinical Cardiology)
(Associate Consultant Cardiology)

Unit of Curemark Healthcare Pvt. Ltd.
: U85300BR2022PTC058364
DRESS:
Colony, Behind Damro Furniture Showroom
Rupaspur Flyover, Bailey Road
aspur, Patna - 801503

CONTACT:
+91- 8544-01-5151 | +91- 8544-02-5151
E-mail : info@aarogyamhdna.com
Website : www.aarogyamhdna.com

Scanned with OKEN Scanner

HDNA AAROGYAM HOSPITAL
CARE | COMPASSION | CURE

PATIENT SAFETY & QUALITY OF CARE — N.A.B.H — PRE ACCREDITED

UHID No.	: HAH2026006670	Request No.	: 44003
Patient Name	: Mrs Kamla Devi	Collection Date & Time	: 14/10/2026 14:53:31
Age/Sex	: 60 Y/F	Receiving Date & Time	: 14/10/2026 14:54:00
Phone/Mob No.	: 9431062787	Reporting Date & Time	: 14/10/2026 15:58:34
Doctor Name	: Dr Prof Ashok Kumar	Billing Category	: Cash
Patient Type	: IPD	Report Stage	: Final
Ward/Bed No.	: Twin Sharing / A		

HEMATOLOGY

Test Name	Result	Unit	Normal Range
COMPLETE BLOOD COUNT (CBC)			
TOTAL W.B.C. COUNT	7600	/cumm	4000-11000
DIFFERENTIAL COUNT (DLC)			
Neutrophils	**80**	%	40-75
Lymphocyte	**15**	%	20-40
Eosinophil	02	%	0-6
Monocytes	03	%	2-10
Basophil	00	%	0-1
RBC Count	**3.81**	10^6/uL	3.9-5.6
HB (Hemoglobin)	**10.2**	g/dl	12-17
HCT	**33.1**	%	35-50
MCV	86.88	fL	80-100
MCH	26.77	pg	26-32
MCHC	**30.82**	g/dL	31-37
RDW-CV	14.6	%	11-16
RDW-SD	46.7	fL	37-54
PLATELET COUNT	2.60	Lacs	1.50-4.50

Dr Ravi Prabhat
MBBS, MD
Consultant Pathologist
Reg. No-BCMR-52497

* * * * * *

Technician	Printed By	Printed Date & Time
Dharmesh	Kamit	15/10/2026 23:47:24

IMPORTANT INSTRUCTION
1. The investigation results should be interpreted in conjunction with the clinical findings by the referring physician.
2. Results may vary between laboratories.
3. These test results are not valid for medico-legal purposes.

Scanned with OKEN Scanner

OPD Dispatch

HDNA AAROGYAM HOSPITAL
CARE | COMPASSION | CURE

PATIENT SAFETY & QUALITY OF CARE
NABH
PRE ACCREDITED

UHID No.	: HAH2026006670	Request No.	: 44003
Patient Name	: Mrs Kamla Devi	Collection Date & Time	: 14/10/2026 14:53:34
Age/Sex	: 60 Y/F	Receiving Date & Time	: 14/10/2026 14:54:08
Phone/Mob No.	: 9431062787	Reporting Date & Time	: 14/10/2026 15:58:58
Doctor Name	: Dr Prof Ashok Kumar	Billing Category	: Cash
Patient Type	: IPD	Report Stage	: Final
Ward/Bed No.	: Twin Sharing / A		

BIOCHEMISTRY

Test Name	Result	Unit	Normal Range
KIDNEY FUNCTION TEST (KFT)			
CREATININE	0.91	mg/dl	0.6-1.40
UREA	17.40	mg/dl	10-40
BUN	**8.13**	mg/dl	10-20
URIC ACID	6.60	mg/dl	2.3-7.0
SODIUM	135.0	mEq/L	135-145
POTASSIUM	3.5	mEq/L	3.5-5.5
CHLORIDE	95.0	mEq/L	95-105

Dr Ravi Prabhat
MBBS, MD
Consultant Pathologist
Reg. No-BCMR-52497

* * * * * *

Technician	Printed By	Printed Date & Time
Dharmesh	Kamit	15/10/2026 23:47:28

1

IMPORTANT INSTRUCTION

1. The investigation results should be interpreted in conjunction with the clinical findings by the referring physician.
2. Results may vary between laboratories.
3. These test results are not valid for medico-legal purposes.

Scanned with OKEN Scanner

OPD Dispatch

HDNA AAROGYAM HOSPITAL
CARE | COMPASSION | CURE

PATIENT SAFETY & QUALITY OF CARE — NABH — PRE ACCREDITED

UHID No.	: HAH2026006670	Request No.	: 44003
Patient Name	: Mrs Kamla Devi	Collection Date & Time	: 14/10/2026 14:53:37
Age/Sex	: 60 Y/F	Receiving Date & Time	: 14/10/2026 14:54:12
Phone/Mob No.	: 9431062787	Reporting Date & Time	: 14/10/2026 15:59:31
Doctor Name	: Dr Prof Ashok Kumar	Billing Category	: Cash
Patient Type	: IPD	Report Stage	: Final
Ward/Bed No.	: Twin Sharing / A		

IMMUNOASSAY

Test Name	Result	Unit	Normal Range
CARDIAC II NT- pro BNP II TYPE NATRIURETIC PEPTIDE (NTproBNP)	13633.0	pg/ml	0-450
TROPONIN-I	<0.01	ng/mL	upto< 0.05

Dr Ravi Prabhat
MBBS, MD
Consultant Pathologist
Reg. No-BCMR-52497

* * * * * *

Technician	Printed By	Printed Date & Time
Dharmesh	Kamit	15/10/2026 23:47:34

IMPORTANT INSTRUCTION

1. The investigation results should be interpreted in conjunction with the clinical findings by the referring physician.
2. Results may vary between laboratories.
3. These test results are not valid for medico-legal purposes.

Unit of Curemark Healthcare Pvt. Ltd.
IN : U85300BR2022PTC058364

DDRESS:
S Colony, Behind Damro Furniture Showroom
ff Rupaspur Flyover, Bailey Road
paspur, Patna - 801503

CONTACT:
+91- 8544-01-5151 | +91- 8544-02-5151
E-mail : info@aarogyamhdna.com
Website : www.aarogyamhdna.com

15-10-2026, 11:50 pm

Scanned with OKEN Scanner

: 60 Y/F
: 9431062787
: Dr Prof Ashok Kumar
: IPD
: Twin Sharing / A

Report Stage

SEROLOGY & IMMUNOASSAY

	Result	Unit	Normal Range
RKER			
(Card Test)	Negative		Negative
d Test)	Negative		Negative>
Card test)	Negative		Negative>

Dr Ravi Prabhat
MBBS, MD
Consultant Pathologist
Reg. No-BCMR-52497

* * * * * *

Printed By
Kamit

Printed Date & Time
15/10/2026 23:47:38

Technician
Dharmesh

1

MPORTANT INSTRUCTION

1. The investigation results should be interpreted in conjunction with the clinical findings by the referring physician.
2. Results may vary between laboratories.
3. These test results are not valid for medico-legal purposes.

Scanned with OKEN Scanner

OPD Dispatch

HDNA AAROGYAM HOSPITAL
CARE | COMPASSION | CURE

PATIENT SAFETY & QUALITY OF CARE
NABH
PRE ACCREDITED

UHID No.	: HAH2026006670	Request No.	: 44018
Patient Name	: Mrs Kamla Devi	Collection Date & Time	: 14/10/2026 20:55:54
Age/Sex	: 60 Y/F	Receiving Date & Time	: 14/10/2026 20:56:07
Phone/Mob No.	: 9431062787	Reporting Date & Time	: 14/10/2026 20:57:12
Doctor Name	: Dr Prof Ashok Kumar	Billing Category	: Cash
Patient Type	: IPD	Report Stage	: Final
Ward/Bed No.	: Twin Sharing / A		

SEROLOGY & IMMUNOASSAY

Test Name	Result	Unit	Normal Range
VIRAL MARKER			Negative
HIV I & II (Card Test)	Negative		Negative>
HCV (Card Test)	Negative		Negative>
HBsAg (Card test)	Negative		

Dr Ravi Prabhat
MBBS, MD
Consultant Pathologist
Reg. No-BCMR-52497

* * * * * *

Technician	Printed By	Printed Date & Time
Dharmesh	Kamit	15/10/2026 23:47:38

1

IMPORTANT INSTRUCTION
1. The investigation results should be interpreted in conjunction with the clinical findings by the referring physician.
2. Results may vary between laboratories.
3.These test results are not valid for medico-legal purposes.

Scanned with OKEN Scanner

HDNA AAROGYAM HOSPITAL
CARE | COMPASSION | CURE

PATIENT SAFETY & QUALITY OF CARE — NABH — PRE ACCREDITED

Patients Name : Kamla Devi	Report Date :13.10.2026
Age/Sex : 60yrs /F	Ref. By : Dr.Prof Ashok Kumar

DOPPLER DATA

Mitral : Normal, E-98cm/s, A-56cm/s, MV DCT-187ms, E/E'-14 = Grade II LV DD

Aortic : Normal, AV Vel-1.34m/s

Tricuspid : Normal, Moderate TR (PASP-60mmHg),

Pulmonary : Normal.PV-0.89m/s.

LVOT : Normal.

Vegetation :Nil.

Thrombus : Nil.

WALL MOTION ABNORMALITIES : Global LV hypokinesia

OTHER FINDINGS : IVC is dilated in (size 2.0 cm)<50% respiratory Collapse

FINAL DIAGNOSIS :
Jerky septum
Dilated LA and LV
Global LV hypokinesia
Severe MR
Moderate TR (PASP-60mmHg), Severe PAH
Severe LV systolic dysfunction with ejection fraction 30%
Grade II LV DD
No Pericardial Effusion
B/L Mild Pleural effusion

Dr. Nishant Tripathy
MD, DM (Cardiology)
FESC, FSCAI
(HOD - Dept of cardiac sciences)

Dr. Ashok Kumar
MD,DM (Cardiology)
AFESC,FSCAI
(Director - Dept of cardiac sciences)

Dr K K Keshri
MBBS, MD
(Fellowship in Clinical Cardiology)
(Associate Consultant Cardiology)

Scanned with OKEN Scanner

HDNA AAROGYAM HOSPITAL
CARE | COMPASSION | CURE

NABH PRE ACCREDITED

Report of Echocardiography/Colour Doppler studies

Patients Name : Kamla Devi Age/Sex : 60yrs /F	Report Date :13.10.2026 Ref. By : Dr.Prof Ashok Kumar

M-MODE

AO : 24mm
LA : 41mm
LVIDd : 60mm
LVIDs : 46mm
LVEF : 30%
IVSD :10mm
PWd :10mm

VALVES

Mitral valve : Severe MR
Aortic valve : Normal
Tricuspid valve : Normal, Moderate TR (PASP-60mmHg),
Pulmonary valve : Normal.

CHAMBERES

Left Atrium : Dilated,
Right Atrium : Normal.
Left Ventricle : Dilated, Severe LV systolic dysfunction
Right Ventricle: Normal. Normal RV systolic function, TAPSE-17mm

SAPTAE

IVS : Normal.
IAS : Normal.

GREAT ARTERIES

Aorta : aortic annulus-1.9cm ,aortic root at level of Sinus-2.6 cm STJ-2.4 cm
Ascending Aorta –3.0cm, Normal size aortic root
Pulmonary Artery : Normal.

Scanned with OKEN Scanner

UHID No.	: HAH2026006670	Request No.	: 43992
Patient Name	: Mrs Kamla Devi	Collection Date & Time	: 14/10/2026 12:34:48
Age/Sex	: 60 Y/F	Receiving Date & Time	: 14/10/2026 12:35:07
Phone/Mob No.	: 9431062787	Reporting Date & Time	: 14/10/2026 12:35:43
Doctor Name	: Dr Prof Ashok Kumar	Billing Category	: Cash
Patient Type	: IPD	Report Stage	: Final
Ward/Bed No.	: Twin Sharing / A		

IMMUNOASSAY

Test Name	Result	Unit	Normal Range
TROPONIN T(RAPID TEST)	NEGATIVE		

Dr Ravi Prabhat
MBBS, MD
Consultant Pathologist
Reg. No-BCMR-52497

* * * * * *

Technician	Printed By	Printed Date & Time
Ujjval	Kamit	15/10/2026 23:47:19

1

IMPORTANT INSTRUCTION

1. The investigation results should be interpreted in conjunction with the clinical findings by the referring physician.
2. Results may vary between laboratories.
3. These test results are not valid for medico-legal purposes.

Scanned with OKEN Scanner

14.10.2026 -0:00
HDNA AAROG
IAS COLONEY
PATNA

60 Years Female

92 bpm
-/- mmHg

QRS	76 ms
QT / QTcBaz	362 / 447 ms
PR	144 ms
P	82 ms
RR / PP	650 / 652 ms
P / QRS / T	38 / 7 / -49 degrees

Normal sinus rhythm
Possible Left atrial enlargement
ST & T wave abnormality, consider inferior ischemia
ST & T wave abnormality, consider anterolateral ischemia
Abnormal ECG

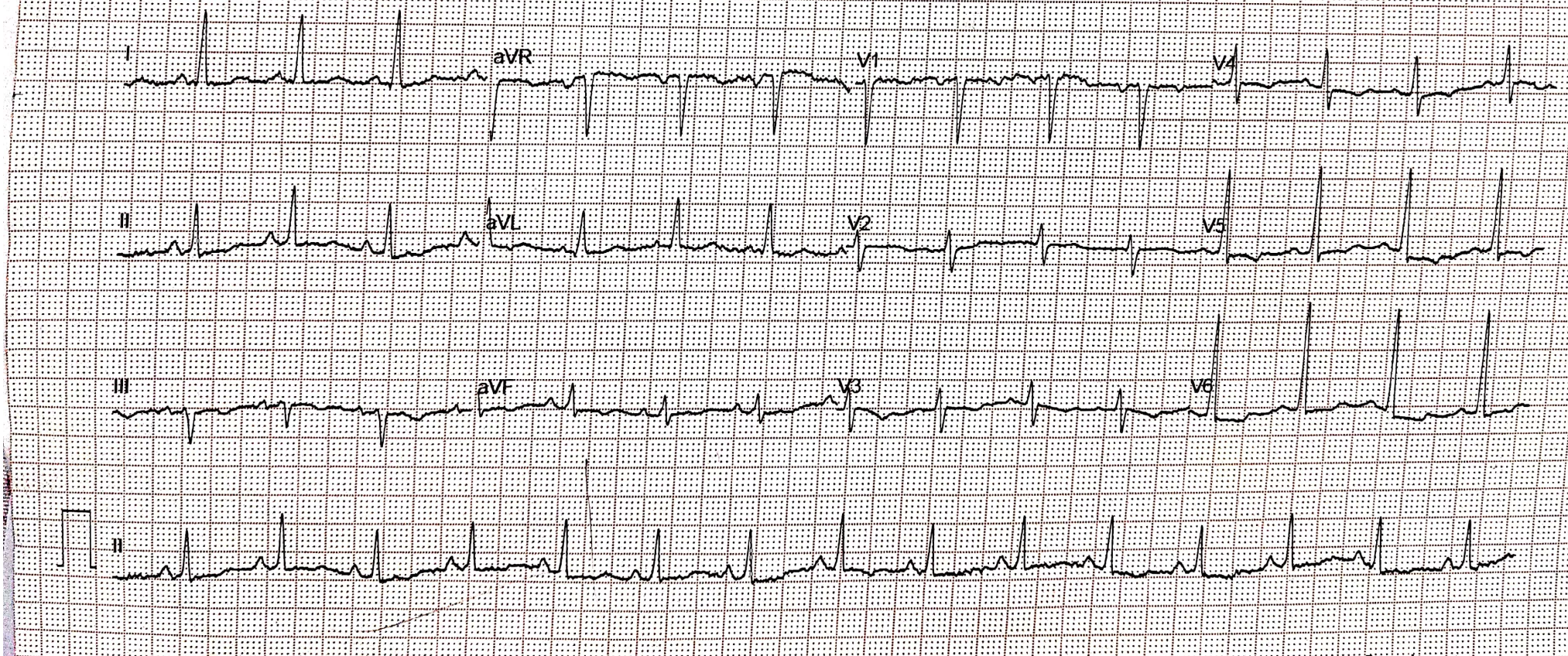

Unconfirmed

GE MAC2000 1.1 12SL™ v241 25 mm/s 10 mm/mV ADS 0.56-20 Hz 50 Hz 4x2.5x3_25_R1 1/1

Scanned with OKEN Scanner

HDNA AAROGYAM HOSPITAL
CARE | COMPASSION | CURE

PATIENT SAFETY & QUALITY OF CARE — NABH — PRE ACCREDITED

UHID	: HAH2026006670	DATE	: 13/10/2026
NAME	: MRS KAMLA DEVI	AGE/SEX	: 60 Y/FEMALE
DAUGHTER	: NISHU SINGH	MOBILE NO.	: 9431062787
ADDRESS	: BALIEY ROAD PATNA BIHAR	DEPARTMENT	: Cardiology

Dr Prof Ashok Kumar
MBBS , MD , DM, (CARDIOLOGY SGPGI, LUCKNOW) , FESC , FACC,FSCAI
Reg..No-BCMR-33140

BP :- 130/90 mm/Hg
Pulse :- 99 /min
Spo2 :- 95%
Temperature
Weight :- 67 Kg

C/O AOK II — ? CAD Agn

O/E Chest - Bil Crs
CVS - S1 S2

TMT → CAG.

ECHO

Adv
1 Cap Rosday Gold (20) 1X1 (1-0-1)
2 Tab Cardekmet (1.5/25) 1X1 (1-0-1)
3 Tab Nitro (2.6) 1X2
4 INJ Lasopla (250) 2 Vyo stat & daily

- Rest as by by Dr Uday Ram
Dr Ashu

A Unit of Curemark Healthcare Pvt. Ltd.
CIN : U85300BR2022PTC058364

ADDRESS:
IAS Colony, Behind Damro Furniture Showroom
Off Rupaspur Flyover, Bailey Road
Rupaspur, Patna - 801503

CONTACT:
+91- 8544-01-5151 | +91- 8544-02-5151
E-mail : info@aarogyamhdna.com
Website : www.aarogyamhdna.com

Scanned with OKEN Scanner